

HOMOEOPATHIC MANAGEMENT OF CHRONIC PEDIATRIC IDIOPATHIC THROMBOCYTOPENIC PURPURA: CASE SERIES

Kundu Tapas ¹ , Kumat Omkar ² , Mirza Gulfisha ³ , Kundu Rita ⁴ , Singh Trupti ³ 

¹Principal Investigator - Homoeopathy in Haemophilia, C/O Sakha the Centre of Research and Charity, Upnagar, Professor and HOD of Medicine, Motiwala (National) Homoeopathic Medical College, Nashik, Maharashtra, India

²Co-Investigator, Homoeopathy in Haemophilia, C/O Sakha the Centre of Research and Charity, Upnagar, Nashik, Maharashtra, India

³Research Associate, Homoeopathy in Haemophilia, C/O Sakha the Centre of Research and Charity, Upnagar, Nashik, Maharashtra, India

⁴Professor and HOD of Physiology, Motiwala (National) Homoeopathic Medical College, Nashik, Maharashtra, India



Received 28 October 2022
Accepted 29 November 2022
Published 09 December 2022

Corresponding Author

Kumat Omkar,
dromkarkumat@gmail.com

DOI [10.29121/granthaalayah.v10.i11.2022.4898](https://doi.org/10.29121/granthaalayah.v10.i11.2022.4898)

Funding: This research received no specific grant from any funding agency in the public, commercial, or not-for-profit sectors.

Copyright: © 2022 The Author(s). This work is licensed under a [Creative Commons Attribution 4.0 International License](https://creativecommons.org/licenses/by/4.0/).

With the license CC-BY, authors retain the copyright, allowing anyone to download, reuse, re-print, modify, distribute, and/or copy their contribution. The work must be properly attributed to its author.



ABSTRACT

Idiopathic Thrombocytopenic purpura (ITP) is an autoimmune disorder characterized by decrease in platelets count in blood, leading to manifestations like spontaneous bleeding such as epistaxis, petechiae, ecchymotic patches or painful bruises, gum bleeding or fatal haemorrhages. Here we present three cases of ITP, its manifestation and homoeopathic management. Wong Baker pain rating scale, Adaptive and Maladaptive behavioral scale were used for assessment. A Naranjo criterion for homoeopathy, casual attribution (MONARCH) inventory was used to assess individual curative response of each case, which elucidated the role of homoeopathy in management of ITP. Homeopathic medicine effectively managed the episodes of bleeding and other symptoms in case of chronic pediatric Idiopathic Thrombocytopenic purpura (ITP).

Keywords: ITP, Hematological Cases, Bleeding, Homoeopathy, Autoimmune, Case Series

1. INTRODUCTION

Idiopathic Thrombocytopenic purpura (ITP) is an autoimmune blood disorder characterized by decrease in platelets count in blood. The normal range of platelets in healthy human being is from 150,000 to 450,000/cu mm¹. The word Idiopathic

refers to unknown cause, thrombocytopenia means decrease in platelets, and purpura refers to purple discoloration of the skin as bruise. ITP no longer considered as idiopathic, now known as Immune Thrombocytopenic Purpura. [McCRAE KE. \(2011\)](#) It only has antibodies against platelets; therefore it is isolated thrombocytopenia. The Auto antibodies are formed against GP IIB/ IIIa. These antibodies get attached to GP IIB/IIIa which are engulfed by macrophages and further destroyed in spleen causes extra vascular destruction. Generally, platelet count >50,000 without bleeding or symptoms are not given treatment, but platelets count <20,000- 50,000 with bleeding are considered severe which causes spontaneous bleeding [Ghulam \(2020\)](#) such as epistaxis, petechiae, ecchymotic patches or painful bruises, gum bleeding. There are two forms of ITP.1) Acute Thrombocytopenic purpura: Usually affects young children ages between 2 to 6 yrs. It is observed most of those children are previously diagnosed or affected by viral infection. The acute usually starts suddenly and it is self-limiting with the recovery rate in 50%- 70% of patients. [Mushtaq et al. \(2014\)](#) 2) Chronic Thrombocytopenic purpura: the onset happen at any age, symptoms last a min, 06 months, several years or lifetime. [Idiopathic Thrombocytopenic Purpura \[2022\]](#) ITP patient suffers from bruising pain, petechial patches, nose, gum bleeding. Subarachnoid, intra cerebral haemorrhage or other internal bleeding are very serious possible complications of ITP. In women's heavy menstrual bleeding is seen, blood in urine and stools. [Low Platelets Count Idiopathic Thrombocytopenia Purpura \(ITP\) \(2011\)](#) The majority of children require no treatment and in 80–85% of cases the disorder resolves within 6 months. About 15–20% of children develop a chronic form of ITP, which, in some cases, resembles the more typical adult disease. Chronic ITP in childhood has an estimated incidence of 0.46 per 100 000 children per year [Reid \(1995\)](#) and prevalence of 4.6 per 100 000 children at any one time [ITP \(2003\)](#). The complications of chronic ITP can be fatal. Management is predicted primarily on the severity of thrombocytopenia and bleeding. Pediatric patients with ITP from infancy to adolescence exhibit heterogeneity in clinical, demographic, and treatment factors.

2. CASE REPORTS

2.1. CASE 1

On 1/04/2017; A 08-year-old boy presented in the OPD with complaints of recurrent epistaxis since 3 ½ years. K/C/O ITP.

2.1.1. PAST HISTORY

The bleeding frequency is around 7-8 episodes of epistaxis every month which accounts for an average of more than 300 episodes till now. The duration of bleeding last for 02 hrs. The onset was usually sudden, mostly aggravated during daytime. Bruised blue, purple rashes on and off at random sites. Usually managed acutely with standard management according to severity of the episode.

2.1.2. LABORATORY FINDINGS

Table 1

Table 1					
Date	24/02/2017	25/02/2017	27/02/2017	1/03/2017	24/03/2017
Hb	11.8	11.0	11.6		10.2
Platelets	56000	60,000	1,20000	<20,000	71,000

Family history- there is no family history of any bleeding or genetic disorders. The marriage between parents is non-consanguineous.

Mind symptom- very diligent about his work and cowardice in nature.

Physical generals-thirstless, very marked desire for sweets and aversion for vegetables

2.1.3. ASSESSMENT WITH SCALES

- 1) Pain score during bleed 8.
- 2) Adaptive and Maladaptive Behavior scales-
Activity level: Very active- score-6
Cooperation: Cooperative- score-6
Communication skills: shy but warms up quickly- score-4

Repertorization and remedial analysis-

- MIND -COWARDICE
- STOMACH -THIRSTLESS
- NOSE-EPISTAXIS – chronic
- SKIN -PURPURA – hemorrhagica
- GENERALS-FOOD and DRINKS-sweets –desire
- GENERALS - FOOD and DRINKS - vegetables - agg.

Figure 1

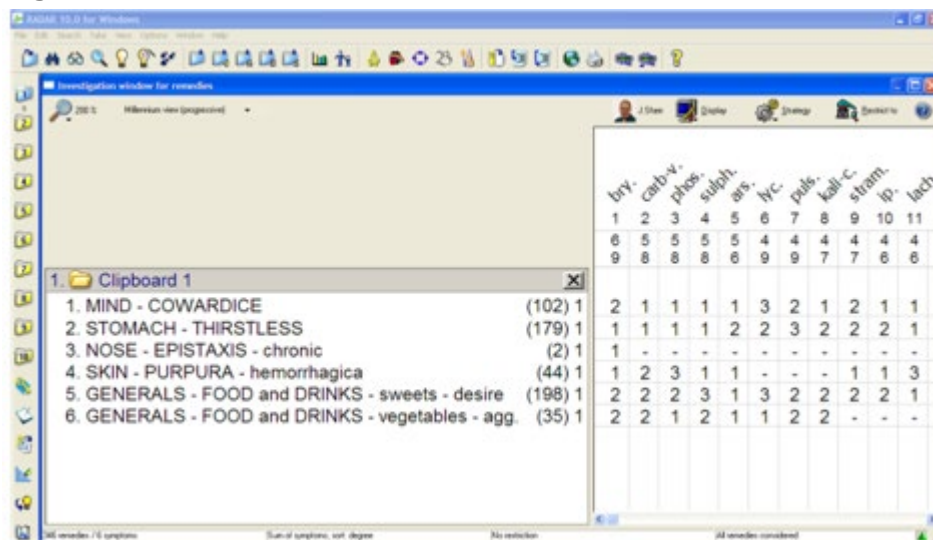

Figure 1

2.1.4. REMEDY

- 1) Bryonia Alba 30 CH / 3 Doses in Sugar of Milk Powder / 24 hourly.
- 2) Rubrum 30 / 2 Drachm in globule no 30 / 4-0-4 globules / 1 Month.

Table 2

Table 2 Follow Up Chart-Case 1			
Date of visit/follow up	Symptomatology	Treatment	Justification
2/05/2017	- Bleeding episode frequency came down from 7-8 times per month to 3-4 times per month. -The duration of bleeding reduced from 2 hours to around 20 minutes. -Platelet count -55,000 -Petechial haemorrhage frequency also reduced.	Bryonia Alba 30 CH / 1 Dose in Sugar of Milk Powder / Stat. Rubrum 30 / 2 Drachm in globule no 30 / 4-0-4 globules / 1 Month.	The patient was better.
2/8/2017	-Two episodes of epistaxis. With reduced severity and duration to 10 minutes. -No petechial haemorrhages seen	Bryonia Alba 30 CH / 1 Dose in Sugar of Milk Powder / Stat. Rubrum 30 / 2 Drachm in globule no 30 / 4-0-4 globules / 1 Month.	The patient was better.
2/3/2019	-Epistaxis 1 day ago, which lasted for 10 minutes, with mild pain and severity. -No petechial haemorrhages seen	Rubrum 30 / 2 Drachm in globule no 30 / 4-0-4 globules / 1 Month.	The patient was better.
5/1/2022	-No episode of epistaxis since last 3 years	Rubrum 30 / 2 Drachm in globule no 30 / 4-0-4 globules / 1 Month.	The patient had no complaints.

Table 3

Table 3 Assessment of Scale-Case 1		
Scale Used	Before	After
1 Adaptive /maladaptive (modified) behavioural scale-		
Activity level- score	6	6
Co-operation- score	6	8
Communication Skill- score	4	6
2 Wong baker pain rating scale	8	0

2.2. CASE 02

27/12/2019; A 07-month age, male child was brought to OPD, with presenting complaints of eruption over body due to allergic reaction of allopathic medicine. He had K/C/O ITP and Steve Johnson Syndrome.

2.2.1. PAST HISTORY

of fever. He had habit of bed wetting, sensitive to allopathic medicine.

2.2.2. LABORATORY FINDINGS

Bone marrow aspiration reports mentioned clinical impression of ITP. CBC reports: HB-9.5%, PLT:-12x10³, WBC: 6.8x10³, RBC:4.02 x 10⁶.

Mind symptoms –contradictive and very stubborn.

Physical generals-desires spicy.

2.2.3. ASSESSMENT WITH SCALES

- 1) Pain score during bleed 6.
- 2) Adaptive and Maladaptive Behavior scales-
Activity level: Very active- score-6
Cooperation: Cooperative- score-6
Communication skills: shy but warms up quickly- score-6

2.2.4. REPERTORIZATION AND REMEDIAL ANALYSIS

- MIND -CONTRADICTION-disposition to contradict
- MIND –HAUGHT
- NOSE –EPISTAXIS
- GENERALS-FEVER-after, agg.
- GENERALS-ALLERGIC constitution
- GENERALS - MEDICINE - allopathic - abuse of

Figure 2

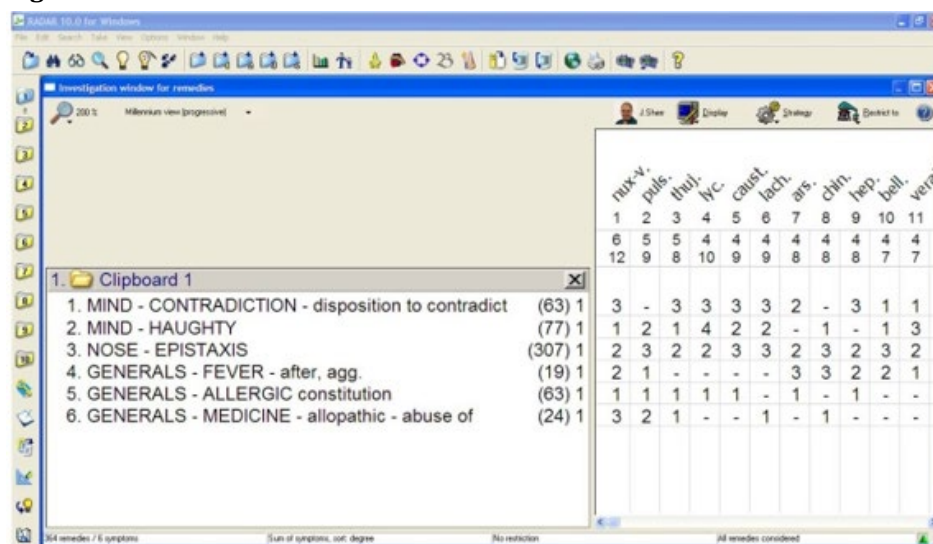

Figure 2

2.2.5. REMEDY

Considering the nature and totality of symptoms he was prescribed -

- 1) Nux Vomica 200 CH / 3 Doses in Sugar of Milk Powder / 1 Dose stat then SOS.
- 2) Rubrum 30 / 2 Drachm in globule no 30 / 4-0-4 globules / 1 Month.

Table 4**Table 4 Follow Up Chart –Case 2**

Date of visit/follow up	Symptomatology	Treatment	Justification
27/12/2019	Allergic reaction better. No bleeding episode.	Rubrum 30 / 2 Drachm in globule no 30 / 4-0-4 globules / 1 Month.	The patient was better.
29/1/2020	Epistaxis with cold coryza and fever.	Lachesis Muta 200 CH /1 dose in Sugar of Milk Powder / Stat. Rubrum 30 / 2 Drachm in globule no 30 / 4-0-4 globules / 1 Month.	Indication through Repertory and HMM.
2/03/2020	Patient was better with no fresh complains.	Rubrum 30 / 2 Drachm in globule no 30 / 4-0-4 globules / 1 Month.	The patient was better.

Table 5**Table 5 Assessment of Scale –Case 2**

Scale Used			
		Before	After
1	Adaptive / maladaptive (modified) behavioural scale-		
	Activity level- score	6	6
	Co-operation- score	6	8
	Communication Skill- score	6	6
2	Wong baker pain rating scale		
		6	0

2.3. CASE NO. 03

On 5/1/21; A 07-year-old boy known case of ITP came with complaints of epistaxis since 03 years < night. Bilateral profound sensory neural hearing loss. Skin itching with purplish discoloration.

2.3.1. PAST HISTORY

Dengue fever twice at age of 02 years and 5 years.

2.3.2. FAMILY HISTORY

Parents had consanguineous marriage.

2.3.3. LABORATORY FINDINGS

Blood reports Hb-9.9%, RBC: 3.58, WBC: -4800, Plt: 1.10.

2.3.4. MIND SYMPTOM

Fear of cats, dogs. unable to concentrate.

2.3.5. PHYSICAL GENERALS

Anemia, sleeps on abdomen.

2.3.6. REPERTORIZATION AND REMEDIAL ANALYSIS

- MIND - CONCENTRATION - difficult - children, in
- MIND - FEAR - cats; of
- MIND - FEAR - dogs, of
- GENERALS - FOOD and DRINKS - spices – desire
- GENERALS – ANEMIA
- SLEEP - POSITION - abdomen, on
- HEARING – LOST

Figure 3

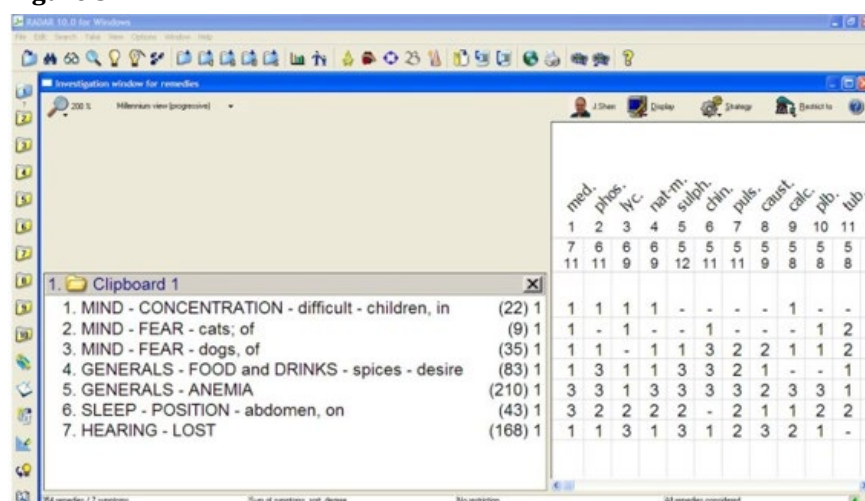

Figure 3

2.3.7. REMEDY

By taking totality of symptoms, he was prescribed -
 Medorrhinum 200 CH / 3 Doses in Sugar of Milk Powder / Weekly once.
 Rubrum 30 / 2 Drachm in globule no 30 / 4-0-4 globules / 1 Month.

2.3.8. ASSESSMENT WITH SCALES

- 1) Pain score during bleed 8.
- 2) Adaptive and Maladaptive Behavior scales-
 Activity level: Very active- score-6
 Cooperation: Cooperative- score-4
 Communication skills: shy but warms up quickly- score-4

2.3.9. FOLLOW UP

he had bleeding episode 3-4 times after which there was no episode, was prescribed – Medorrhinum 1M/ 1 dose - stat. There was itching which reduced day by day with no bleeding episode till now.

Table 6

Table 6 Follow Up Chart-Case 3

Date of visit/follow up	Symptomatology	Treatment	Justification
18/2/2021	No bleeding episode. Itching persist.	1) Medorrhinum 1 M/single dose in sacchrum lactis powder. 2) Rubrum 30 / 2 Drachm in globule no 30 / 4-0-4 globules / 1 Month.	Bleeding episodes were better, but medicine was repeated for the skin symptoms.
3/5/2021	No bleeding episode. Itching reduced.	Rubrum 30 / 2 Drachm in globule no 30 / 4-0-4 globules / 1 Month.	Patient was better.
14/07/2021	No bleeding episode and patient was healthy in general.	Rubrum 30 / 2 Drachm in globule no 30 / 4-0-4 globules / 1 Month.	Patient was better

Table 7

Table 7 Assessment of Scale-case 3

Scale Used		
	Before	After
1 Adaptive /maladaptive (modified) behavioural scale-		
Activity level- score	6	6
Co-operation- score	4	8
Communication Skill- score	4	6
2 Wong baker pain rating scale	8	0

Table 8

Table 8 Patient Outcome Assessment on Modified Naranjo Criteria in Homeopathy (MONARCH) Assessment of Both Patient are Separated by a / (H-343/H-361)

Domains		Yes			No			Not Sure or N/A
		Case 1	Case 2	Case 3	Case 1	Case 2	Case 3	
1	Was there an improvement in the main symptom or condition for which the homeopathic medicine was prescribed?	+2	+2	+2			-	-

2	Did the clinical improvement occur within a plausible timeframe relative to the drug intake?	+2	+1	+1	-	-
3	Was there an initial aggravation of symptoms?				+1	+1
4	Did the effect encompass more than the main symptom or condition (i.e., were other symptoms ultimately improved or changed)?	+1	+1	+1	-	-
5	Did overall well-being improve? (Suggest using validated scale)	+1	+1	+1	-	-
6A	Direction of cure: did some symptoms improve in the opposite order of the development of symptoms of the disease?	0	0	0	-	-
6B	Direction of cure: did at least two of the following aspects apply to the order of improvement of symptoms: -from organs of more importance to those of less importance? -from deeper to more superficial aspects of the individual? -from the top downwards?	0	0	0	-	-
7	Did "old symptoms" (defined as non-seasonal and non-cyclical symptoms that were previously thought to have resolved) reappear temporarily during the course of improvement?	0	0	0	-	-
8	Are there alternate causes (other than the medicine) that—with a high probability—could have caused the improvement? (Consider known course of disease, other forms of treatment, and other clinically relevant interventions)	+1	+1	+1	-	-
9	Was the health improvement confirmed by any objective evidence? (e.g., laboratory test, clinical observation, etc.)	+2	+2	+2	-	-
10	Did repeat dosing, if conducted, create similar clinical improvement?	+1	+1	+1	-	-
Total score		11	10	10		

Note: Maximum score=13, minimum score = -6

3. DISCUSSION

Acute immune thrombocytopenic purpura (ITP) being autoimmune affects about 2–8 out of 100,000 children per year [Blanchette and Carcao \(2000\)](#), [B. Bussel, \(2001\)](#), [C. Kuhne \(2003\)](#). Acute and chronic idiopathic thrombocytopenic purpura (ITP) is traditionally based on the duration of thrombocytopenia at the cut-off point of 6 months after diagnosis [Imbach et al. \(2006\)](#). There are no randomized trials to support the effectiveness of any specific approach in treatment of ITP [Vesely et al. \(2003\)](#). This article presents 3 case reports of the diagnosed cases of ITP and its homoeopathic management. A Thorough case taking was done to obtain the individualistic features the case and important and characteristic points are presented. The medicine was prescribed using Schroyens F., Synthesis 9.0 repertory from RADAR 10.0 software sand differentiation from homoeopathic Materia Medica

and considering the dominant miasm. All three cases were among the pediatric age group and were chronic in nature. The commonest form in pediatric age group is acute ITP, which resolves spontaneously within 6 months. But these three cases were chronic form of ITP which needed intervention. Amongst the three cases only one case revealed consanguinity of marriage between parents. This case was more genetically affected as it had profound sensory neural bilateral deafness, whereas other two cases had no such genetic disorder along. Two cases had past history of viral fevers. Epistaxis and skin symptoms were common presentation in all three cases. Wong Baker pain rating scale and adaptive /maladaptive behavioral scale were used for assessment. Modified Naranjo criteria for homoeopathy, casual attribution (MONARCH) inventory was used to assess individual curative response of each case, which elucidated the role of homoeopathy in management of ITP.

Individualised homoeopathic medicine Bryonia alba [Figure 1](#), Nux Vomica [Figure 2](#), and Medorrhinum [Figure 3](#) were used respectively in three cases for treatment of ITP. The selection was based on homeopathic principles of similimum. The homoeopathic medicines improved condition of the patient both physically and mentally. Reporting of case is in accords to HOM-CASE-CARE guidelines [Van Haselen \(2016\)](#). A case series of only 3 case is however inadequate to conclude the exact efficacy of homoeopathy in ITP, for which further control trials are necessary. Platelet counts did not increase significantly yet bleeding control was achieved with the medicines. Therefore, more elaborative diagnostic test is needed to know the exact mechanism of bleeding control.

4. CONCLUSION

Homoeopathic medicines managed effectively the cases of idiopathic thrombocytopenic purpura.

5. DECLARATION OF PATIENT CONSENT

The authors certify that they have obtained appropriate patient consent in written from the parents. The parents have given consent clinical information for the sake of scientific interest and publication of data.

CONFLICT OF INTERESTS

None.

ACKNOWLEDGMENTS

None.

REFERENCES

- [Bussel, J. B. \(2001\). Novel Approaches to Management of Immune Thrombocytopenic Purpura : Results of Recent Trials. ASH Meeting Orlando \(FL\) USA, Dec 7-11, 2001. Blood Education Program 2001, 5288- 5305.](#)
- [Blanchette, V., And Carcao, M. \(2000\). Approach to the Investigation and Management of Immune Thrombocytopenic Purpura in Children. Semin Hematol. 37, 2991- 3006. \[https://doi.org/10.1016/S0037-1963\\(00\\)90108-2\]\(https://doi.org/10.1016/S0037-1963\(00\)90108-2\).](#)
- [C. Kuhne T. \(2003\). Investigation And Management of Newly Diagnosed Childhood Idiopathic Thrombocytopenic Purpura : Problems and Proposed Solutions.](#)

- Journal Pediatr Hematol Oncol 25, 524-52. <https://doi.org/10.1097/00043426-200312001-00006>.
- Chandran, R. (2019). Pain Assessment in Children Using a Modified Wong Baker Faces Pain Rating Scale. *International Journal of Clinical Preventive Dentistry*. 15(4), 202-5. <https://doi.org/10.15236/ijcpd.2019.15.4.202>.
- Ghulam, Y. (2020). Cure of Immune Thrombocytopenic Purpura: A Homeopathic Approach. *GSC Biological and Pharmaceutical Sciences*. 10(3), 085-8. <https://doi.org/10.30574/gscbps.2020.10.3.0053>.
- ITP A. (2003). Guidelines for the Investigation and Management of Idiopathic Thrombocytopenic Purpura in Adults, Children and in Pregnancy. *Br J Haematol*. 120(1), 574-96. <https://doi.org/10.1046/j.1365-2141.2003.04131.x>.
- Idiopathic Thrombocytopenic Purpura [Internet]. Google.Com. [2022].
- Imbach, P., Kühne, T., Müller, D., Berchtold, W., Zimmerman, S., Elalfy, M., and Buchanan, G.R. (2006). Childhood ITP : 12 Months Follow-Up Data from the Prospective Registry I of The Intercontinental Childhood ITP Study Group (ICIS). *Pediatric Blood and Cancer*. 46(3), 351-6. <https://doi.org/10.1002/pbc.20453>.
- Lamba, C.D., Gupta, V.K., Van Haselen R, Rutten, L., Mahajan, N., Molla, A.M., and Singhal, R. (2020). Evaluation of the Modified Naranjo Criteria for Assessing Causal Attribution of Clinical Outcome to Homeopathic Intervention as Presented in Case Reports. *Homeopathy*, 109(04), 191-7. <https://doi.org/10.1055/s-0040-1701251>.
- Low Platelets Count Idiopathic Thrombocytopenia Purpura (ITP) (2011). *Homoeopathy Treatment and Homoeopath*.
- McCRAE KE. (2011). Immune Thrombocytopenia: No Longer 'Idiopathic'. *Cleveland Clinic Journal of Medicine*. 78(6), 358. <https://doi.org/10.3949/ccjm.78gr.10005>.
- McGrew, K.S., and Bruininks, R.H. (1990). Defining Adaptive and Maladaptive Behavior Within a Model of Personal Competence. *School Psychology Review*. 19(1), 53-73. <https://doi.org/10.1080/02796015.1990.12087338>.
- Mushtaq, N., Alam, M.A., and Fadool, Z. (2014). Idiopathic Thrombocytopenic Purpura in Children : A 10 Years' Experience at Tertiary Care Hospital. *J Pak Med Assoc*. 64(12), 1358-62.
- Van Haselen, R.A. (2016). Homeopathic Clinical Case Reports : Development of a Supplement (HOM-CASE) to the CARE Clinical Case Reporting Guideline. *Complementary Therapies In Medicine*, 25, 78-85. <https://doi.org/10.1016/j.ctim.2015.12.019>.
- Vesely, S.K., Perdue, J.J., Rizvi, M.A., Terrell, D.R., And George, J.N. (2003). Management of Adult Patients With Persistent Idiopathic Thrombocytopenic Purpura Following Splenectomy. *Annals of Internal Medicine*, 140, 112-120. <https://doi.org/10.7326/0003-4819-140-3-200402030-00012>.